Wound Healing Activity of Cyperus rotundus Linn.

A. PURATCHIKODY*, C. NITHYA DEVI AND G. NAGALAKSHMI1

Department of Pharmacy, School of Engineering and Technology, Bharathidasan University, Tiruchirappalli-620 024. ¹Department of Pharmaceutical Chemistry, The Erode College of Pharmacy, Erode-638 112, India.

The present study was aimed to evaluate the wound healing activity of extract of tuber parts of *Cyperus rotundus*. It is a well-known plant in Indian traditional medicine. On the basis of traditional use and literature references, this plant was selected for evaluation of wound healing potential. An alcoholic extract of tuber parts of *Cyperus rotundus* was examined for wound healing activity in the form of ointment in three types of wound models on rats: the excision, the incision and dead space wound model. The extract ointments showed considerable difference in response in all the above said wound models as comparable to those of a standard drug nitrofurazone ointment (0.2% w/w NFZ) in terms of wound contracting ability, wound closure time and tensile strength.

Wound may be defined as a loss or breaking of cellular and anatomic or functional continuity of living tissue¹. Wound healing is a complex phenomenon involving a number of processes, including induction of an acute inflammatory process, regeneration of parenchymal inflammatory process², migration and proliferation of both parenchymal and connective tissue cells, synthesis of extracellular matrix (ECM) proteins, remodelling of connective tissue and parenchymal components, and acquisition of wound strength³. All these steps are orchestrated in a controlled manner by a variety of cytokines including growth factors⁴. Some of these growth factors like platelet-derived growth factor B (PDGF), transforming growth factor B (TGF-B), fibroblast growth factor (FGF) and epidermal growth factor (EGF) have been identified in self-healing wounds². In chronic wounds, the normal healing process is disrupted due to some unknown reasons, and in such cases, exogenous application of certain growth-promoting agents or compounds which can enhance the *in situ* generation of these growth factors is required to augment the healing process. Several factors delay or reduce wound healing, including bacterial infection, necrotic tissue, interference with blood supply, lymphatic blockage and diabetes mellitus. Generally if the above factors could be inhibited/controlled by any agent, increasing healing rate could be achieved⁵.

*For Correspondence

E-mail: puratchikodypharma@yahoo.co.in

Cyperus rotundus Linn. (Family Cyperaceae), commonly

known as mustaka, is a pestiferous perennial weed with dark green glabrous culms, arising from a system of underground tubers found throughout India^{6,7}. The tubers are useful as infusion or as a soup in fever, diarrhoea, dysentery, dyspepsia, vomiting and cholera. Fresh tubers are applied on the breast in the form of paste or plaster as galactagogue. Paste is applied to scorpion stings and when dried, to spreading ulcers⁷. The acetone and ethanol extracts of tubers were found to possess anti-bacterial activity⁸. It is one of the plants mentioned in the literature having claims of activity against liver disorders9. The tubers of the plant are used as anthelmintic, antihistaminic, antiemetic, antipyretic, hypotensive, smooth-muscle relaxant and emmenagogue in uterine complaints¹⁰. The plant has also been reported to have antimalarial, tranquillizing, hepatoprotective against carbon tetrachloride induced liver damage, lipolytic action and reduced obesity by releasing enhanced concentration of biogenic amines from nerve terminals of the brain, which suppressed the appetite centre¹¹. The plant has also been reported to have antimalarial, tranquillizing action as well as hepatoprotective action against carbon tetrachloride induced liver damage. It is said to have lipolytic action and also property that helps reduce obesity by releasing enhanced concentration of biogenic amines from nerve terminals of the brain that suppress the appetite centre¹¹. It is also reported to have anti-inflammatory activity ¹².

It contains a wide variety of phytoconstituents that are useful in the treatment of different ailments and includes sesquiterpene 4 α -, 5 α -, oxidoeudesm-11-en-3 α -ol, cyperene-1 (a tricyclic sesquiterpene), cyperene-2 (a bicyclic sesquesterpene hydrocarbon), cyperenone, and α -cyperone¹², mustakone (a new sesquesterpene ketone), β -selinene, sugetriol triacetate (a new sesquesterpenoid), sugenol (sesquesterpenic ketol)¹³; the essential oil including copadiene, epoxyguaiene rotundone, cyperenol, cyperolone, eugenol, cyperol, isocyperol, α and β -rotunol, kobusone, isokobusone¹², δ -cadinene and calamenone; a flavonol glycoside, rhamnetin 3-Orhamnosyl-(1 \rightarrow 4) rhamnopyranoside and β -sitosterol¹¹. A survey of literature reveals that no systematic approach has been made to study the wound healing activity of tubers of this plant. In the present work, we have investigated the wound healing activity of the ethanol extract of Cyperus rotundus in an ointment form.

Fresh rhizomes of *Cyperus rotundus* Linn. were collected from Namakkal District, Tamilnadu, during the months of May-June 2003. The identity of the tubers has been confirmed by using all official monographic specifications¹⁴. Tubers were dried under shade, pulverised by a mechanical grinder and passed through a 40 mesh and then stored in a well-closed container for further use.

The powdered tubers (500 g) were extracted with ethanol (90% w/v) for 24 h using a Soxhlet extractor. This ethanol extract was concentrated to dryness under reduced pressure and controlled temperature (50-60°) to yield solid masses that were completely free from solvents (12.3%). The different concentrations (0.5, 1 and 2% w/w) of extract ointment were prepared using simple ointment base BP¹⁵.

Male Wistar rats (150-180 g) were selected for the present investigation. The animals were maintained at a wellventilated, temperature-controlled (30±1°) animal room for 7 d prior to the experimental period. The animals were provided with food and water ad libitum. The animals were divided into six groups of six rats each as follows: Group I rats were treated with simple ointment base (control). Group-II rats were treated with a reference standard 0.2% w/w nitrofurazone (NFZ) ointment. Group III, IV and V rats were treated with 0.5, 1 and 2% w/w of extract ointments respectively. The extract ointments (0.5, 1 and 2% w/w) at a quantity of 0.5 g were applied once daily to treat different groups of animals. The simple ointment base and 0.2% w/w NFZ ointment were applied in the same quantity to serve as control and standard respectively. Before performing these experiments, ethical clearance was obtained from Institutional Animal Ethics Committee (CPCSEA Registration No. 418).

In the excision wound model¹⁶⁻¹⁸, the full-thickness excision wounds were made on the rats by removing a 500 mm² piece of skin from the depilated backs after being anaesthetized with anaesthetic ether by the open-mask method. After skin excision, the wound was left open to the environment. Male Wistar rats (150-180 g) were used in this study and worked-up as above. The groups were treated in the same manner as mentioned in the animal experimentation. Wound healing potential was monitored by wound contraction and wound closure time (Table 1). Wound contraction was calculated as percentage reduction in wound area (Fig.1). The progressive changes in wound area were monitored planimetrically by tracing the wound margin on graph paper on wounding day, followed by 6th, 12th and 18th day.

For the incision wound model¹⁹⁻²¹, the animals in each

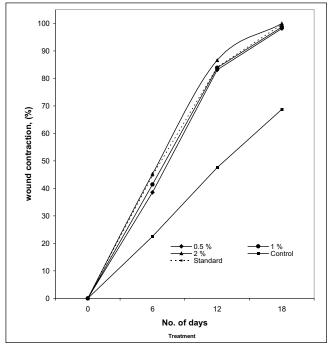

Fig. 1: Effect of alcoholic extract of *Cyperus rotundus* ointments on Excision and Incision wound. (% wound contraction)

group were anaesthetized with anaesthetic ether, and two paravertebral long incisions of 6 cm length were made through the skin and cutaneous muscles at a distance of about 1.5 cm from the midline on each side of the depilated back of the rats. After the incision was made, the parted skin was kept together and stitched at 0.5 cm intervals continuously and tightly using surgical thread (No. 000) and a curved needle (No.11). All the groups were treated in the same manner as mentioned in the case of excision wound model. Extract ointments, simple ointment base (control), and standard drug were applied once daily for 9 d. When the wounds were cured thoroughly, the sutures were removed on day 9 and the tensile strength of the healed wound was measured on day 10 by continuous and constant water flow technique by the method of Lee (Table 1) 22,23 .

Physical changes in the granuloma tissue were studied in

this model. Under light ether anaesthesia, in the rats, subcutaneous dead space wounds were inflicted in the region of the axilla and groin by making a pouch through a small nick in the skin.²⁴ Granuloma formation was induced by implanting grass piths in those regions. Cylindrical grass pith measuring 2.5 cm in length and 0.3 cm in diameter was introduced into the pouch. The wounds were sutured and mopped with alcoholic swabs. Animals were placed into their individual cages after recovery from anaesthesia. Excision of the granulomas from the surrounding tissues were performed on the 10th post-wounding day under light ether anaesthesia. Granuloma surrounding the grass piths were excised and slit open. The tensile strength of the piece measuring about 15 mm in length and 8 mm in width (obtained by trimming the rectangular strip of granuloma tissue) was determined on the 10th post-wounding day by adopting continuous water flow technique of Lee^{22,23}. The buffer extract of the wet granuloma tissue was used for the determination of tensile strength²⁵. The results are expressed as mean±SEM and statistical significance was evaluated zby using Student's t test Vs control group. P < 0.001 implies significance²⁶.

The effect of extract ointments, NFZ ointment (standard) and simple ointment base (control) in the excision wound model and in the incision wound model were assessed by measuring the wound area and tensile strength respectively. The data including wound area (mm²) and tensile strength of healed wound was furnished in Table 1. The present investigation revealed that the test extract in varying concentrations in the ointment base were capable of producing significant wound healing activity on both wound models. The entire test extract ointments used in excision wound model showed significant wound healing effect on days 12 and 18. The results in Table 1 indicate that out of the three extract ointments used in the experiment, ointment prepared with 2% w/w of alcoholic extract of Cyperus rotundus has been found to have relatively more wound healing activity with 100% of

TABLE 1: EFFECT OF ALCOHOL EXTRACT OF CYPERUS ROTUNDUS OINTMENTS ON EXCISION AND INCISION WOUND

Treatment	Excision wound model Wound area (mm²) ± S.E.M Post wounding days				Incision wound model Tensile strength
	0 day	6 th day	12 th day	18 th day	in g ±SEM
Extract ointment (0.5% w/w)	520.75±4.940	324.00±5.590	86.50±1.500*	9.75±0.853*	528±10.1
Extract ointment (1% w/w)	521.50±8.700	305.50±6.300	84.00±2.880*	6.75±0.750*	533±10.7*
Extract ointment (2% w/w)	524.75±5.251	284.00±3.109	70.25±1.314*	0.00±0.000*	539±11.8*
Simple ointment B.P	531.25±1.493	411.50±5.909	278.50±3.095	166.00±1.080	403±13.4
Nitrofurazone ointment (0.2% w/w)	515.70±4.046	285.50±8.800	82.00±1.414	0.50±0.500	545±11.2

*P < 0.001(n=6), P Vs control.

wound closure on day 18 as compared to the standard NFZ. A considerable difference in response between the two extract ointments (0.5 and 1% w/w) was noted on wound closure. The percentage wound contraction is shown in Fig.1. In the incision wound studies, there was a significant increase in tensile strength on day 10 due to treatment with either the extract ointments or the standard NFZ when compared to control. The effect produced by the NFZ ointment (0.2% w/w) application was found to be same as that obtained with the application of the extract ointment (2% w/w) (Table 1).

The results of dead space wound model are given in Table 2. The tensile strengths of the granuloma tissues were determined by water-flow technique of Lee^{22,23}. Extract ointment (1% w/w and 2% w/w) were found to enhance the tensile strength as compared to the control group (P<0.001). The relative distribution of cells, collagen fibres and vessels in different parts of the 10-day-old granulation tissue in inner and outer zone of control group, 1% and 2% w/w extract ointment is shown in Fig. 2-5, respectively. In this wound model, the increase in tensile strength of treated wound may be due to increase in collagen concentration/unit area and stabilisation of the fibres²⁷.

This plant is previously reported to possess antiinflammatory activity and used in spreading ulcers. The process of wound healing occurs in four phases: (i) coagulation, which prevents blood loss, (ii) inflammation and debridement of wound, (iii) repair, including cellular proliferation, and (iv) tissue remodelling and collagen deposition²⁸. Any agent that accelerates the above process is a promoter of wound healing, due to the presence of active terpenes²⁹, flavonol glycosides^{30,31} and β -sitosterol in tuber part of *Cyperus rotundus*. This may be effective in reducing tissue swelling, and oozing of tissue fluids accompanying inflammation revealed a positive healing profile.

TABLE 2: MEAN GRANULOMA TENSILE STRENGTH ON 10TH POST WOUNDING DAY

Treatment	Dead space wound model Tensile strength in g ±SEM
Extract ointment (0.5% w/w)	174.00±1.47
Extract ointment (1% w/w)	240.00±1.37*
Extract ointment (2% w/w)	253.66±1.05*
Simple ointment B.P	167.17±1.47
Nitrofurazone ointment (0.2% w/w) 290.80±1.52

**P<0.001, P Vs control



Fig. 2: Photomicrographs- Inner zone of control group. Photomicrographs shows collagen fibres in inner zone of control group of granulation tissue. Inner zone -Poorly developed matrix collagen fibres indistinguishable.

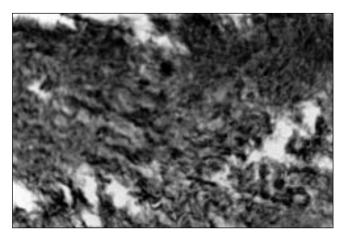

Fig. 3: Outer zone of control group.

Photomicrographs shows collagen fibres in outer zone of control group of granulation tissue. Outer zone- fibres are not arranged in the form of prominent bundles.



Fig. 4: Extract ointment 1%.

Collagen fibres well organized into distinct bundles with increased cellularity.

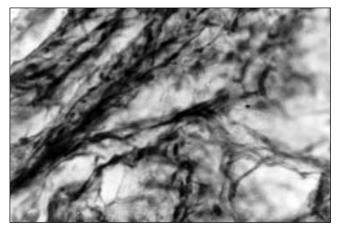

Fig. 5: Extract ointment 2%. Well joined bundles of collagen fibres with minimal cellularity and increased vascularity.

The wound healing property of *Cyperus rotundus* appears to be due to the presence of its active principles, which accelerates the healing process and confers breaking strength to the healed wound. On the basis of the results obtained in the present investigation, it is possible to conclude that the ointment of the extract of *Cyperus rotundus* has significant wound healing activity at all the doses tested.

REFERENCES

- 1. Patil, M.B., Jalalpure, S.S. and Ashraf, A., Indian Drugs, 2001, 38, 288.
- Sunil, K., Parmeshwaraiah, S. and Sivakumar, H.G., Indian J. Exp. Biol., 1998, 36, 569.
- Ramzi, S.C., Vinay, K. and Stanley, R., In; Pathologic Basis of Diseases, Vol. V, WB Saunders Company, Philadelphia, 1994, 86.
- 4. Pierce, G.F., Berg, J.V. and Rudolph, R., Amer. J. Pathol., 1991, 138, 629.
- 5. Saipurana, K., Reddy, N.P. and Babu, M., Indian J. Exp. Biol., 1995, 33, 673.
- Anonymous, In; The Wealth of India: A dictionary of Indian Raw materials and Industrial Products, Vol. III, CSIR, New Delhi, 1992, 424.
- Nadkarni, K.M. and Nadkarni, A.K., In; Indian Materia Medica, 3rd Edn., Vol. I, Popular Prakasan Private Ltd, Mumbai, 1996, 428.

- Puratchikody, A., Jaswanth. A., Nagalakshmi, A., Kanagumeenal, P. and Ruckmani, K., Indian J. Pharm. Sci., 2001, 63, 326.
- 9. Pan, Q. and Lix., Chin. Inleg. Trad West Med., 1985, 57, 350.
- 10. Nadkarni, K.M. and Nadkarni, A.K., In; Indian Materia Medica, 3rd Edn., Vol.I, Popular Prakashan Private Ltd, Mumbai, 1996, 429.
- Gupta, A.K., Eds., In; Quality Standards of Indian Medicinal Plants, Vol. I, Indian Council of Medical Research., New Delhi, 2003, 91.
- Anonymous, In; The Wealth of India : A dictionary of Indian Raw materials and Industrial Products, Vol. II, CSIR, New Delhi, 1992, 333.
- Rastogi, R.P. and Mehrotra, B.N., In; Rastogi, R.P., Eds., Compendium of Indian Medicinal Plants, Vol.II, CDRI, Lucknow and Publication and Information Directorate., New Delhi, 1969, 143.
- Gupta, A.K., Eds., In; Quality Standards of Indian Medicinal Plants, Vol. I, Indian Council of Medical Research., New Delhi, 2003, 89-94.
- British Pharmacopoeia, Vol. II, British Pharmacopoeia Commission, HMSO Publication Centre, London, 1993, 1096.
- Saha, K., Mukherjee, P.K., Das, J., Saha, B.P. and Pal, M., J. Ethnopharmacol., 1997, 56, 139.
- 17. Morton, J.P. and Malone, M.H., Arch. Int. Pharmacodyn. Ther., 1972, 196, 117.
- 18. Prasad, D. and Rao, C.M., Indian J. Exp. Biol., 1995, 33, 845.
- 19. Udupa, S.L., Udupa, A.L. and Kulkarni, D.R., Fitoterapia, 1994, 65, 141.
- 20. Ehrlich, H.P. and Hunt, T.K., Ann. Surg., 1969, 170, 203.
- 21. Taranalli, A.D. and Kuppast, I.J., Indian J. Pharm. Sci., 1996, 58, 117.
- 22. Lee, K.H., J. Pharm. Sci., 1968, 57, 1238.
- Bairy, K.L., Jacob, A.P. and Somayaji., Indian J. Exp. Biol., 1995, 33, 201.
- 24. Turner, R.A., In; Screening Methods in Pharmacology, 1st Edn., Academic Press, New York, 1965, 152.
- 25. Mukherjee, P.K., In; Quality Control of Herbal Drugs, 1st Edn., Business Horizons, New Delhi, 2002, 548.
- Armitage, P., In; Statistical Methods in Medical Research, 1st Edn., Blackwell Scientific Publications, London, 1971, 217.
- Suguna, L., Sivakumar, P. and Chandrakasan, G., Indian J. Exp. Biol., 1996, 34, 1208.
- 28. Evans, P., Physiotherapy., 1980, 20, 256.
- 29. Rosen, H., Proc. Soc. Exp. Biol. Med., 1967, 125, 279.
- Sara, S.P., Withal, K.S., Srinivasan, K.K., Udupa, A.L., Kulkarni, D.R. and Rajgopal, P.K., Fitoterapia, 1990, 61, 263.
- 31. Fleischner, A.M., Cosmet. Toileteries, 1985, 100, 45.

Accepted 18 February 2006 Revised 7 April 2005 Received 4 January 2005 Indian J. Pharm. Sci., 2006, 68 (1):97-101